# What is the best diagnosis?

- A. Malignant melanoma
- B. Microcystic adnexal carcinoma
- C. Metastatic adenocarcinoma
- D. Sebaceous carcinoma
- E. Morpheaform basal cell carcinoma

Metastatic adenocarcinoma,  
consistent with breast primary

# Pearls



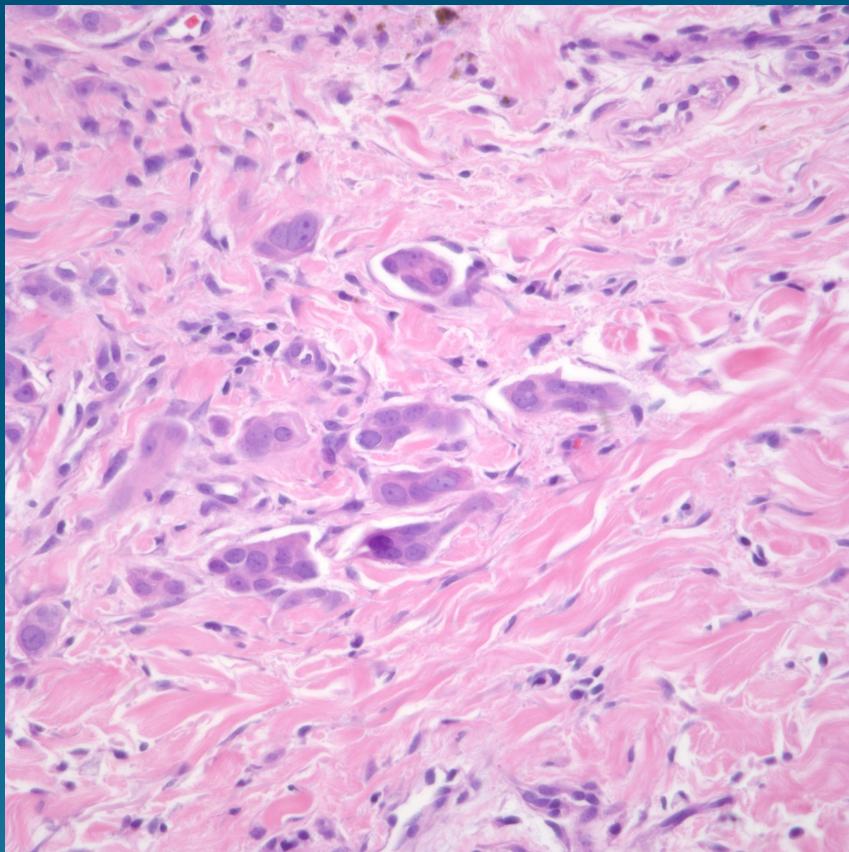

- Diffuse replacement of dermis by pleomorphic epithelial cells with focal glandular differentiation
- Usually entirely dermal based but may rarely have epidermal involvement
- Look for lymphovascular invasion
- Need clinical history and additional immunohistochemical markers for confirmation